

PATIENT PRESENTING CLINICAL SIGNS

Kira Hernandez History: Pregnancy check.

SPECIES Physical Examination: N/A.

Canine Urinalysis: N/A.

BREED CBC: N/A.

Husky Serum Biochemistry: N/A.

Radiographic Findings: N/A.

SEX

MN

AGE

1 year

WEIGHT

58 #

INTERPRETED BY

Remo Lobetti, BVSc,
MMedVet (Med), PhD,
Dipl. ECVIM

IMAGING PERFORMED BY

Denise Bruno LVT, RDMS

HOSPITAL NAME

Ideal Pet Vet Clinic

REFERRING VET

Dr Kolta

INVOICE

303869

DATE

2/7/23

ULTRASONOGRAPHIC EXAMINATION OF THE ABDOMEN

Urinary System

Full urinary bladder with a normal thickness and appearance of the wall. Normal anechoic urine with no sediment or uroliths evident.

Normal trigone area, proximal urethra, and iliac blood vessels.

Normal iliac lymph nodes. Ureters not visualized.

Kidneys not visualized.

Reproductive System

Fetuses visible with normal appearance and heart beats.

Adrenal Glands

Not visualized.

Spleen

Not visualized.

Liver

Not visualized.

Gastrointestinal

Not visualized.

Pancreas

Not visualized.

Free Abdomen

Mesenteric lymph nodes not visualized.
No ascites evident.



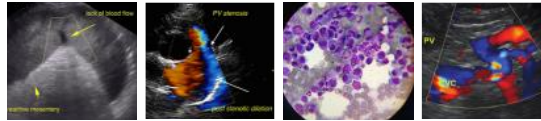

PATIENT ULTRASONOGRAPHIC FINDINGS

Kira Hernandez

Primary findings:

SPECIES

- Normal pregnancy.

Canine

Secondary findings:

BREED

- None.

Husky

INTERPRETATION OF THE FINDINGS & FURTHER RECOMMENDATIONS

Normal pregnancy with no fetal distress evident.

SEX

IMAGES

MN

Fetus

AGE

1 year

WEIGHT

58 #

INTERPRETED BY

Remo Lobetti, BVSc,
MMedVet (Med), PhD,
Dipl. ECVIM

IMAGING PERFORMED BY

Denise Bruno LVT, RDMS

HOSPITAL NAME

Ideal Pet Vet Clinic

REFERRING VET

Dr Kolta

INVOICE

303869

DATE

2/7/23



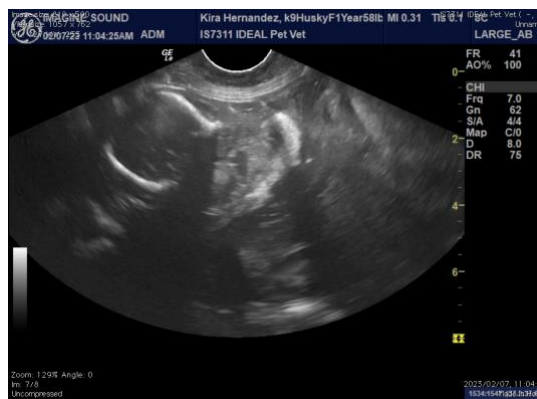

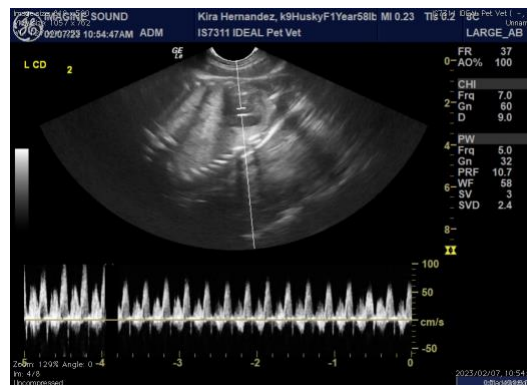

The information and recommendations provided are based on the images presented by the referring veterinarian. No evaluation can be communicated regarding pathology that was not visible in the image/video clips provided.

Thank you for this referral. If the clinical or image interpretation does not parallel your findings or if I can be of any further assistance, please contact me.

Remo Lobetti, BVSc, MMedVet (Med), PhD, Dipl. ECVIM (Internal Medicine)
rlobetti@mweb.co.za